Caso 1

Nodulo  
grigiastro  
omogeneo di  
3 cm del  
testicolo in  
uomo di 27  
anni





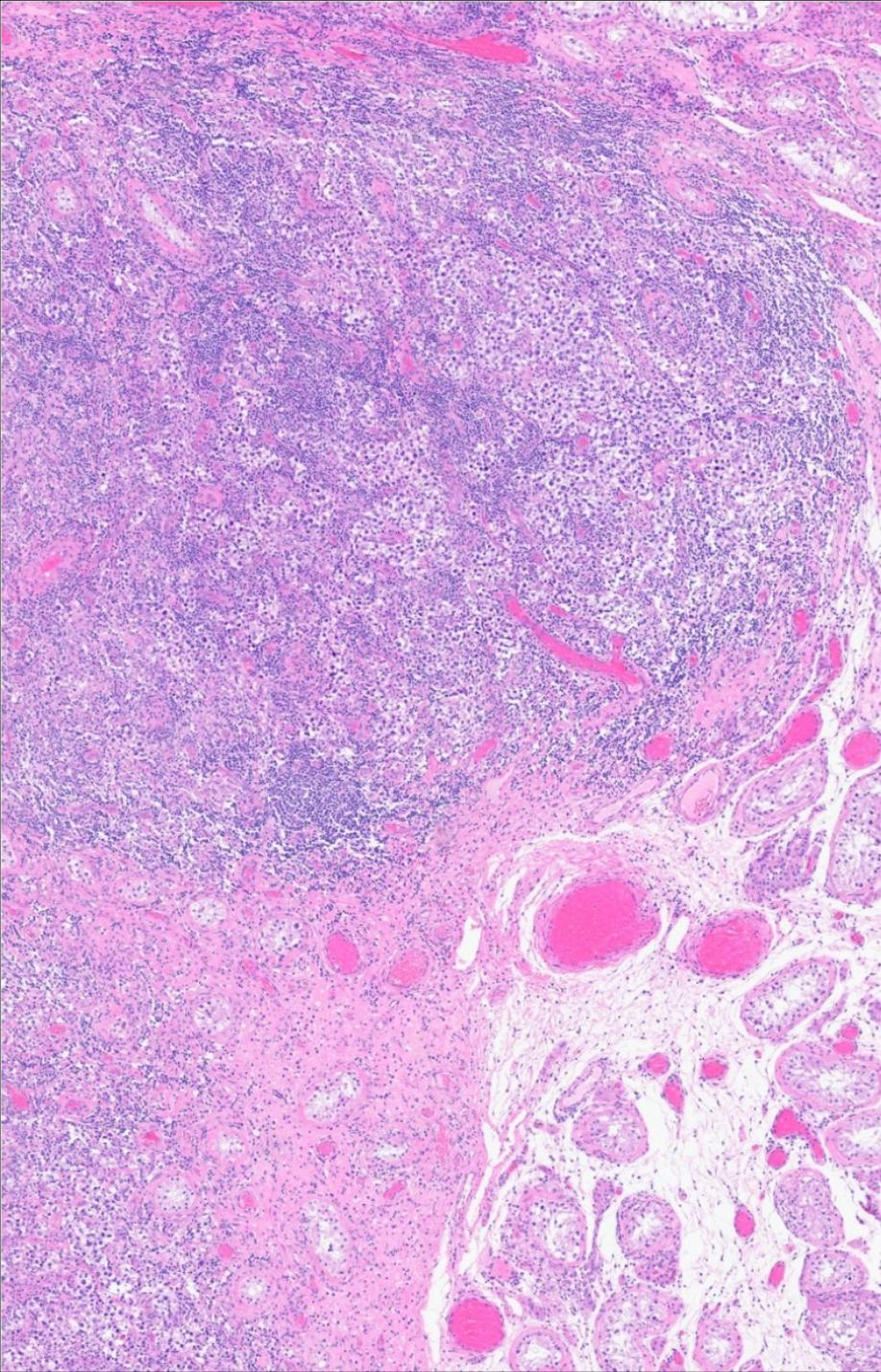

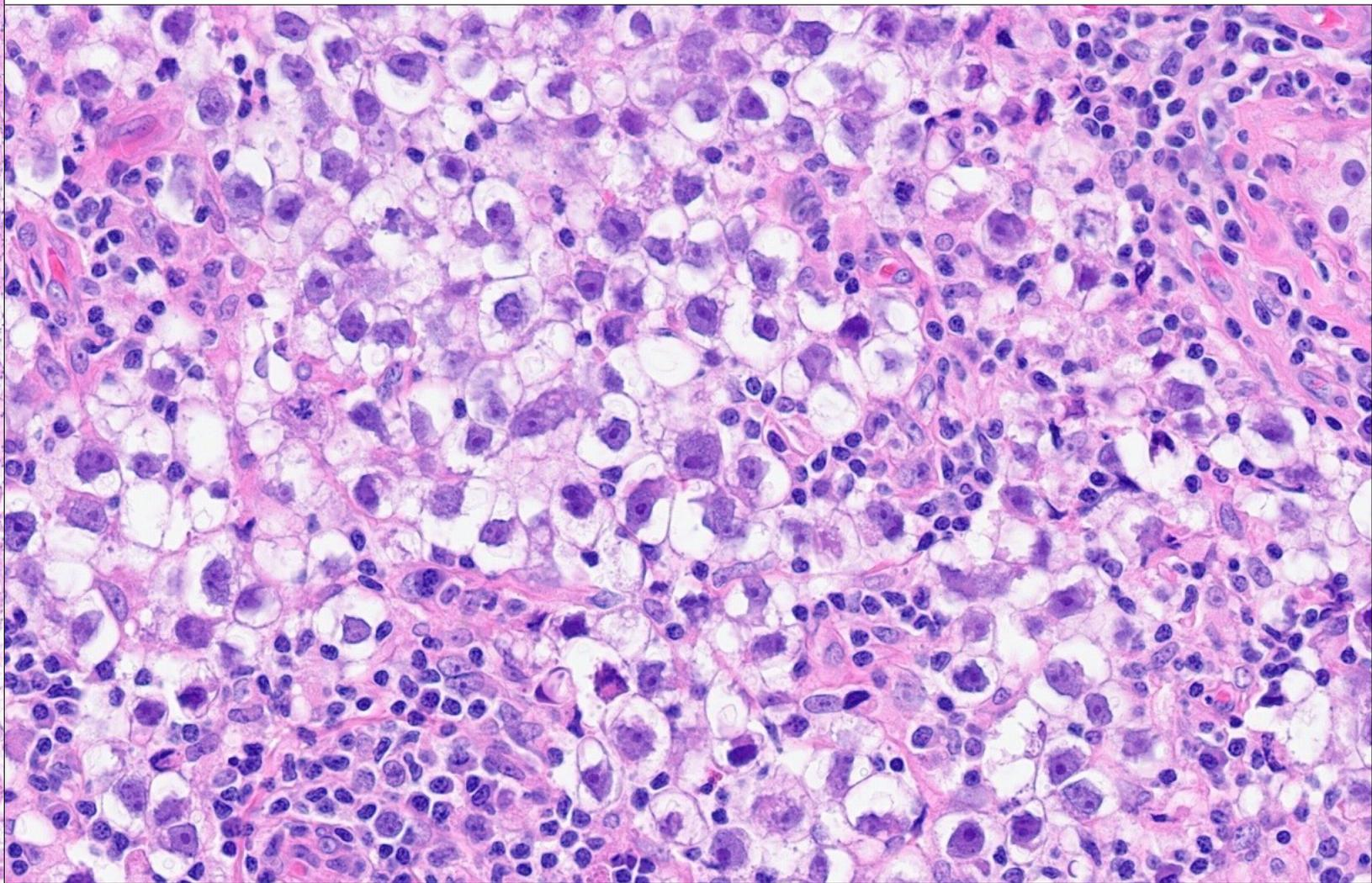

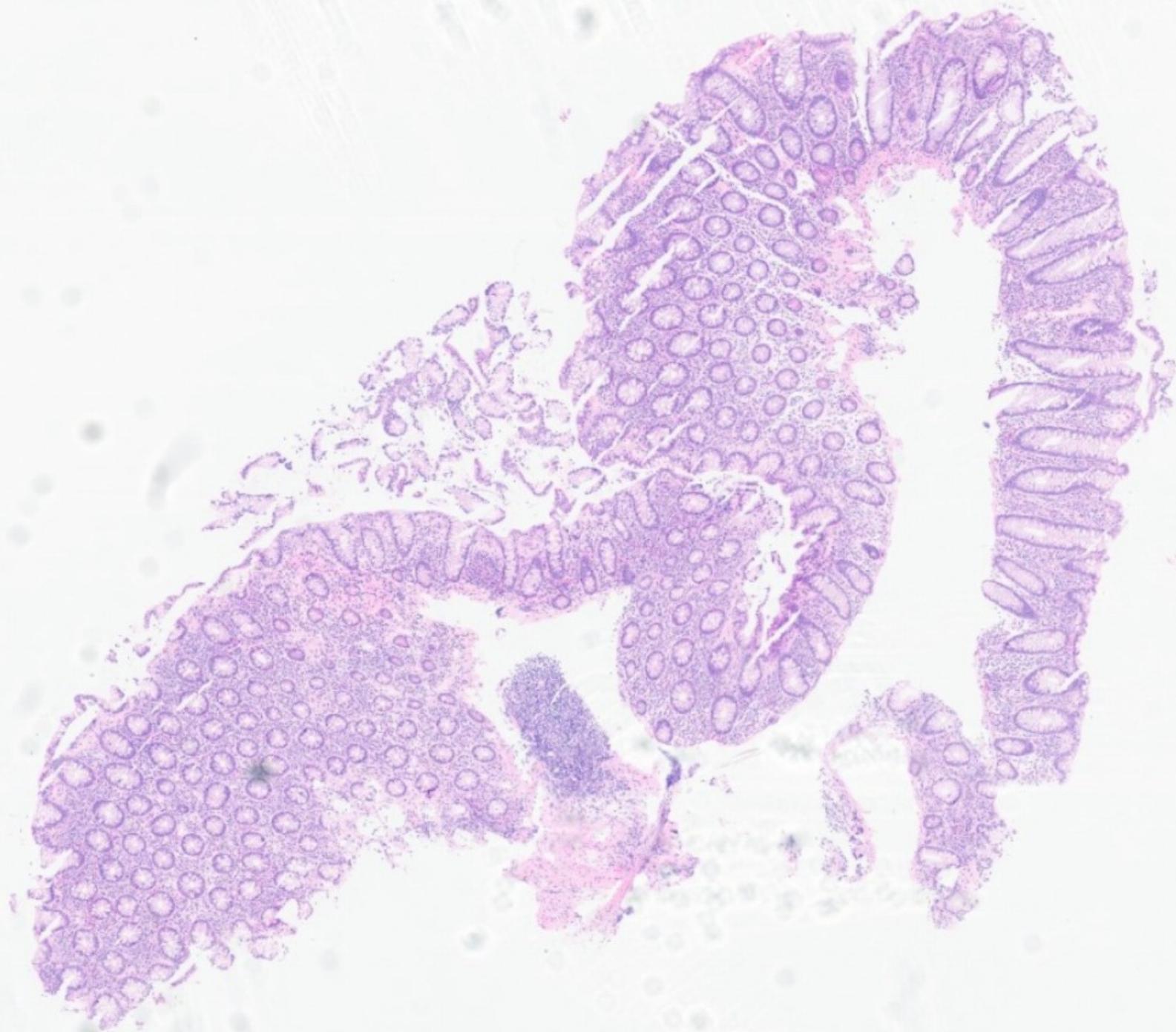

## Caso 2

Biopsia del  
colon in  
donna di 65  
anni con  
diarrea e  
colonscopia  
negativa

